Horse Dental Anatomy



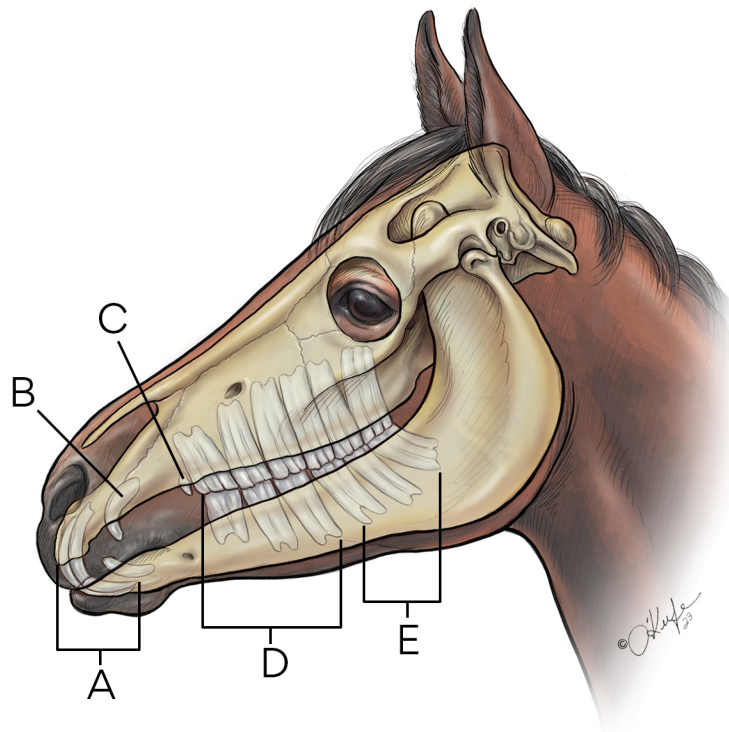

petMD
by chewy

- A.** Incisors **B.** Canine **C.** Wolf tooth **D.** Premolars
E. Molars