Navicular Bone in Horse



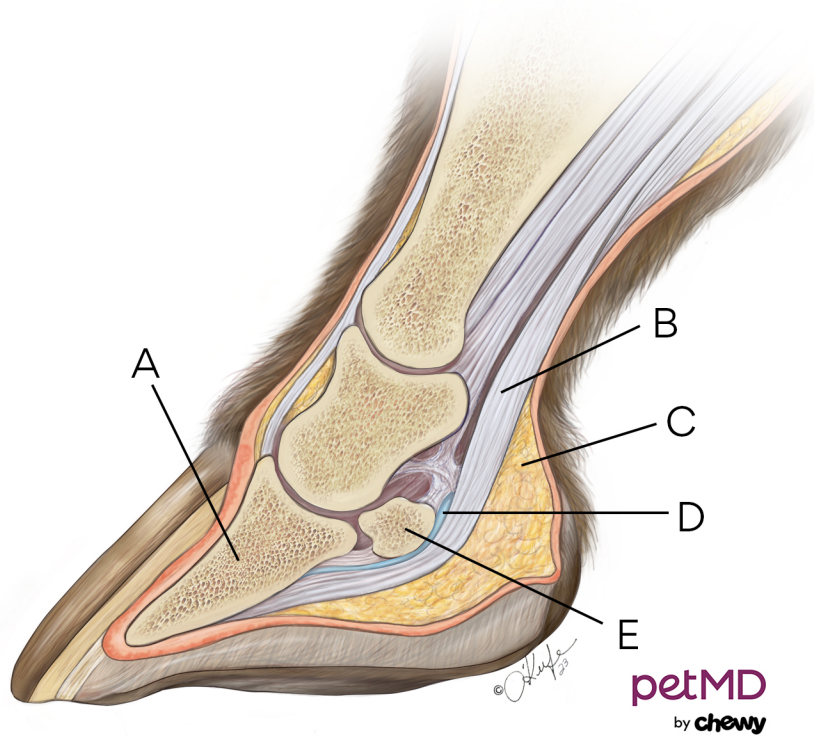

- A.** Coffin bone **B.** Deep digital flexor tendon
C. Digital cushion **D.** Navicular bursa **E.** Navicular bone