Puppy and Adult Dog Dental Anatomy



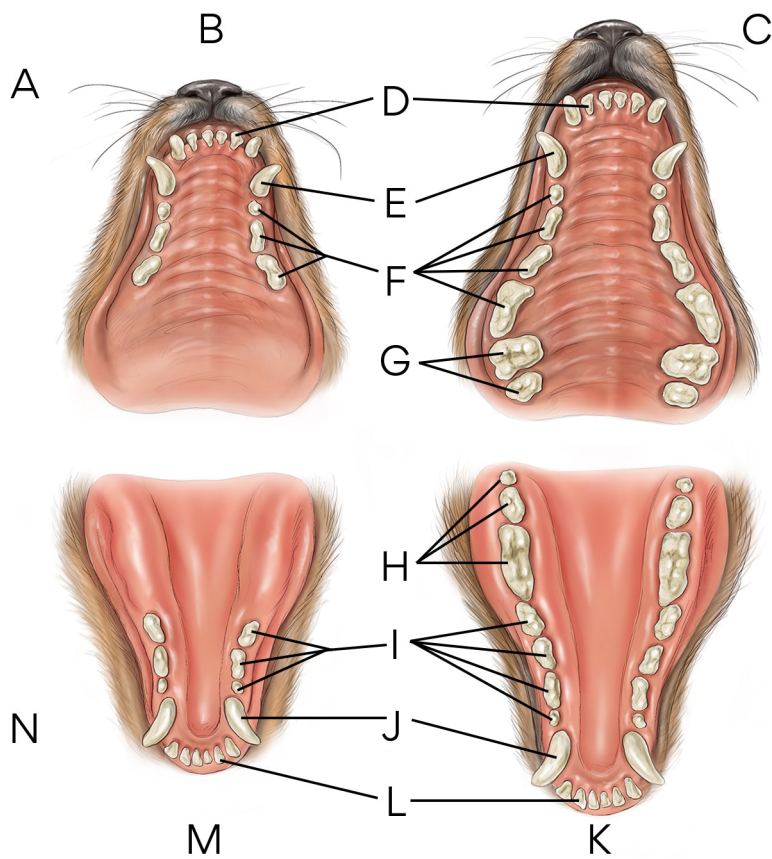

- A.** Upper jaw **B.** Puppy **C.** Adult dog **D.** Incisors
E. Canine **F.** Premolars **G.** Molars **H.** Molars
I. Premolars **J.** Canine **K.** 42 Teeth **L.** Incisors
M. 28 Teeth **N.** Lower Jaw