Luxating Patella in Cats

Normal knee



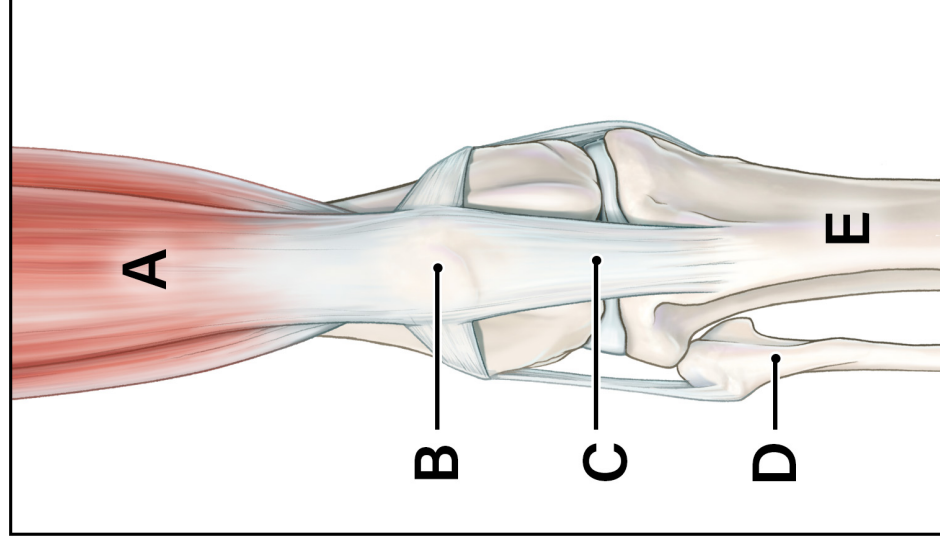

Luxated patella



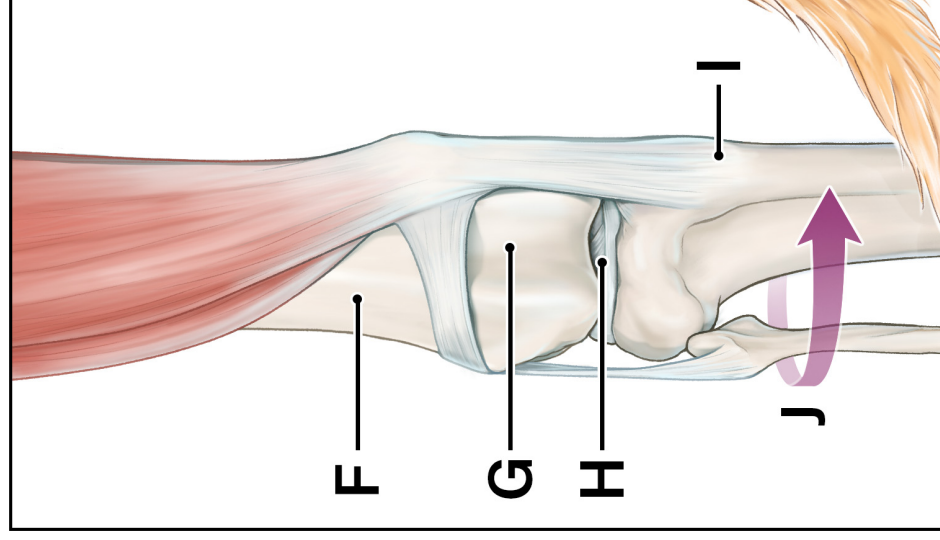

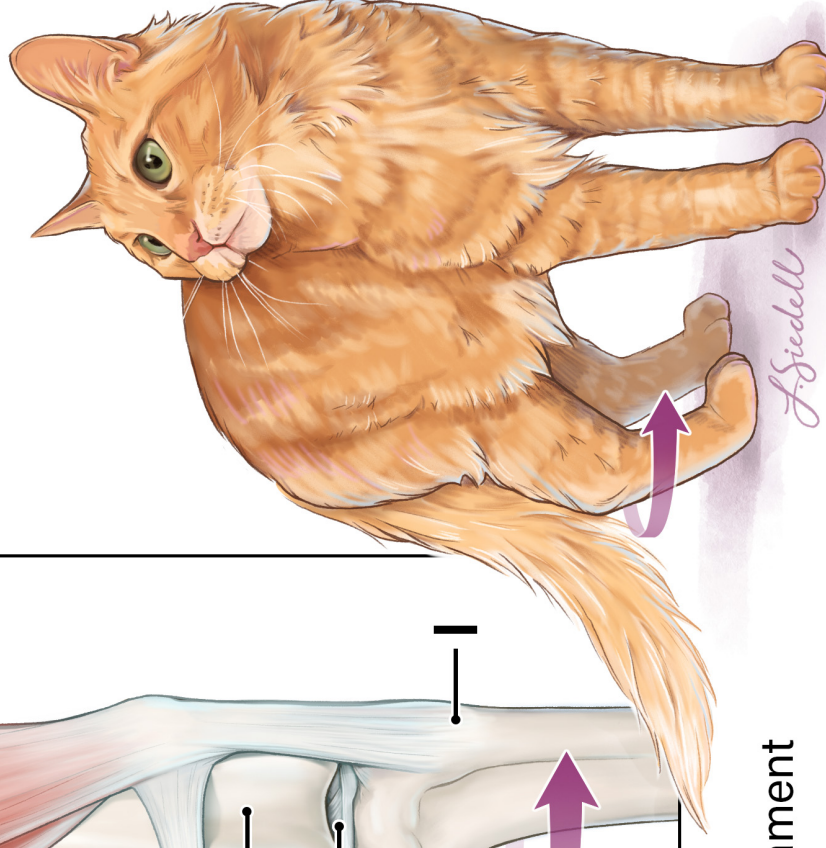

- A. Quadriceps B. Patella C. Patellar ligament
D. Fibula E. Tibia F. Femur G. Trochlear groove
H. Cruciate ligaments I. Tibial tuberosity
J. Inward rotation of tibia

J. Siedell

petMD

by **chewy**